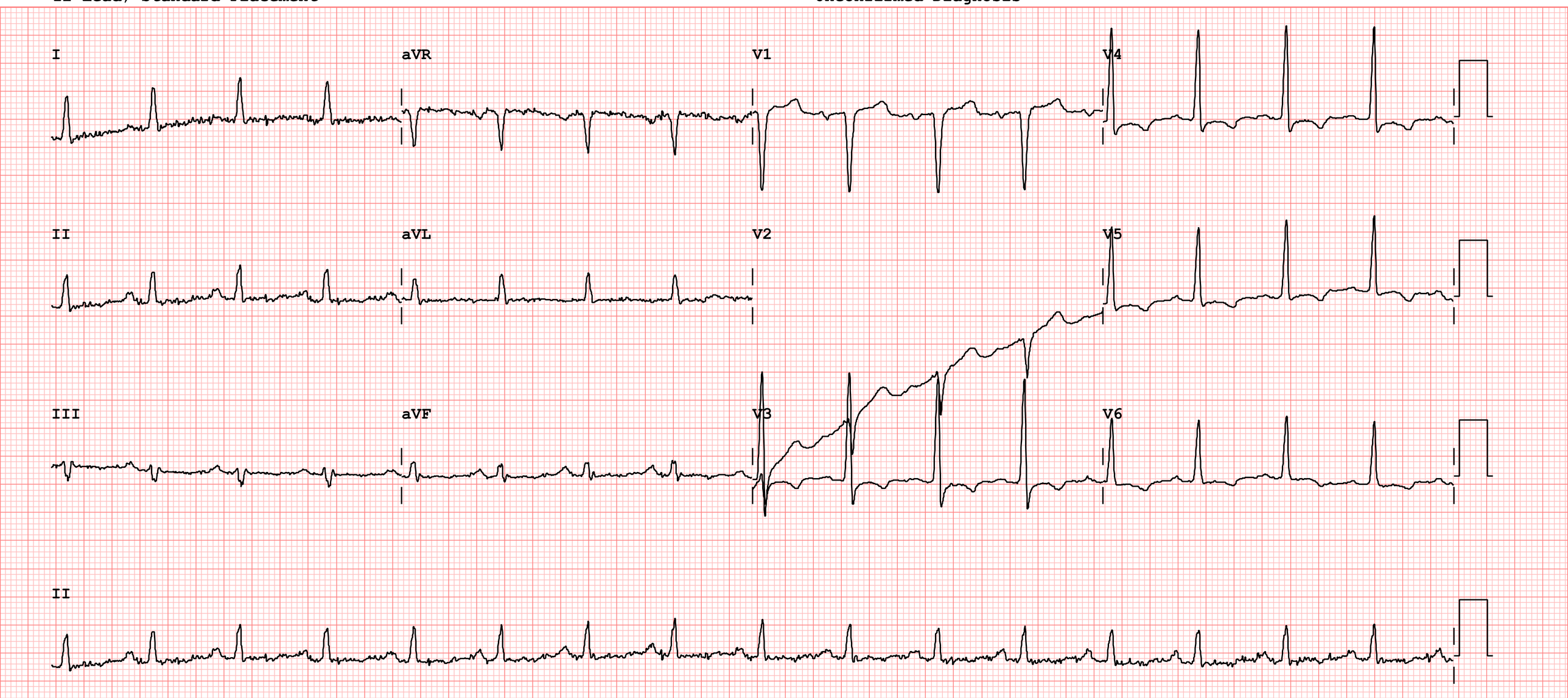
PONUGOTI ASHOK RAO 11/11/2022 12:37:09

69 Years Male SRINIVASA HEART CENTRE,HNK,WGL.

Rate	96	. SINUS RHYTHM.....normal P axis, V-rate 50- 99
RR	625	. ANTEROSEPTAL INFARCT, OLD.....Q >40mS, V1-V2
PR	187	. BORDERLINE REPOLARIZATION ABNORMALITY.....ST dep & abnormal T
QRSD	98	. BASELINE WANDER IN LEAD(S) V2
QT	350	
QTcB	443	
QTcF	409	
--AXIS--		
P	72	
QRS	20	
T		

- ABNORMAL ECG -

12 Lead; Standard Placement Unconfirmed Diagnosis



Device: Speed: 25 mm/sec Limb: 10 mm/mV Chest: 10.0 mm/mV F 60~ 0.15-150 Hz 100B CL P?